

《单词百科:pons是什么意思?pons怎么发音?pons的解释和用法》

英语单词pons是什么意思?pons怎么读?pons怎么发音?美加网为您整理了pons的解释、用法、例句、词组等相关学习资料。下面跟小编一起来看看吧!



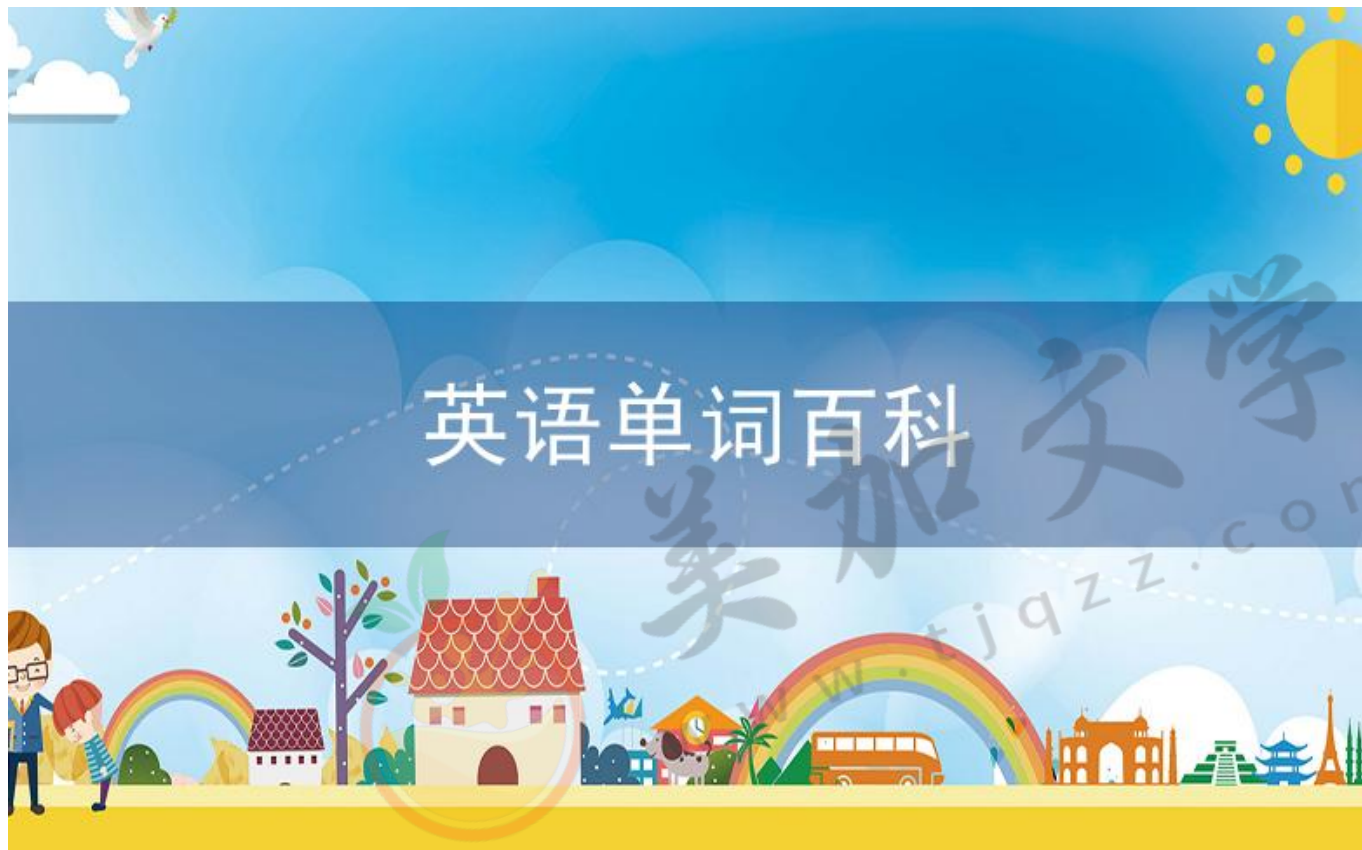

pons怎么读

pons的读音:[p ɔ nz]

pons的意思

1、n.桥，连接部分;

pons的双语例句

1、Conclusion: MRI showed cerebellar hemisphere, ventral pons, middle cerebellar peduncles and olive atrophies in OPCA patients.

结论: OPCA的MR表现 主要为小脑半球、桥脑腹侧、小脑中脚和延髓橄榄的萎缩.

2、They are in the pons part of the brain stem.

这些神经细胞位于脑干的脑桥部位.

3、Large nerve Bundles connect the cerebellum to the medulla, pons, and midbrain.

小脑通过大的神经束与延髓、 桥脑、 中脑联系.

4、The anterior part of the embryonic hindbrain, which gives rise to the cerebellum and pons.

后脑胚胎后脑的前面部分, 后发育成小". '脑'. "和". '桥'. ".

5、The pons, the cerebellum and the medulla oblongata composed the hindbrain.

脑桥、 小脑和延髓组成了后脑.

6、In rats brain, MTR showed different values between pons and frontal lobe.

并且在大白鼠脑显示出桥脑高于额叶.

7、The capillary density on the human medulla oblongata and pons was analysed using stereology method.

采用立体学方法对5例人延髓脑桥毛细血管密度作了观测.

8、Unsymmetric volume of cerebral peduncle and basilar part of pons was revealed on conventional MRI.

在常规MRI扫描时发现双侧大脑脚或脑桥基底部体积不对称,而无脑内病损.

9、There were also slightly hypodense shadow with hazy border in the basal part of the pons.

桥脑基底部也有稍低密度影,边缘模糊.

10、MRI showed abnormal image in the spinal, white matter, thalamus and pons.

MRI示脊髓、 脑白质、 丘脑和桥脑均受累.

11、The process begins when cells in the pons start producing a flood of electrochemical signals.

当脑桥细胞开始产生一种带有电化学信号的血流时,梦即开始.

12、Developmental venous anomaly of the pons.

发育异常的静脉桥.

以上是美加网为您整理的pons怎么读的相关信息，希望对大家有一定的帮助。查看更多关于pons的用法、pons的释义、pons的相关详情请点击：<https://dict.tjqzz.com/pons>



美加文学
www.tjqzz.com